Esthetics, caries control and gingival health with a versatile giomer composite system

Author_Jack D. Griffin Jr., DMD, MAGD

Fig. 1_Patient concerned with swollen gums and holes in teeth.

Fig. 2_He had braces removed the previous year and said he never

Fig. 3_He had generalized sensitivity to sweets and cold. Composites were to be done on 23 teeth over three appointments.

Fig. 4_He did not brush "very often" and really liked soda and energy drinks. He seemed committed to improving things in his mouth.

Fig. 5_Diode laser gingivoplasty was done after local anesthetic using low wattage and brush strokes.

Fig. 6_Preparations were done as conservatively as possible with a 330 bur, finish diamond and slow-speed round bur. Caries indicator was used to verify decay removal.

_There are many direct composite materials that have the strength to be used in the posterior and a level of esthetics acceptable in the anterior dentition.¹ Direct anterior composites must meet the minimum cosmetic demands of the patient while posterior restorations must provide resistance to mechanical forces.²-5

In patients with questionable hygiene, dietary habits and a history of caries, we must also choose materials that have properties such as fluoride release and high polishability to decrease the effects of a less than ideal oral environment.⁶

A composite system has been developed with a surface pre-reacted glass ionomer (S-PRG) that has shown to have high esthetic properties as well as significant release of fluoride ions into the dentin and re-chargeability.^{7,8}

"Beautifil II and Beautifil Flow Plus (Shofu, San Marcos, Calif.) are universal nano-hybrid composites with the durability and esthetics to satisfy the demands of the profession while also providing long-

term tissue health by sustained fluoride release from the S-PRG filler particles." A potential reduction of secondary caries and maintenance of surface luster has been shown long-term with this material.^{10,11}

The small nano-sized filler has a mean particle size of just 0.8 μ m, along with a filler load by weight of 83 percent, making it suitable for almost any clinical situation, including incisal edge replacement and posterior restorations in occlusion. ¹²

The versatility of these products, coupled with the giomer technology, make them unique in the dental marketplace and a strong choice in almost any clinical situation.

The flowable comes in two viscosities with a varying degree of flowability, each with similar physical properties strong enough to withstand occlusal forces in posterior restorations. The zero flow, FOO, is a stackable flow with almost no movement or slump when syringing. The low flow, FO3, is a great universal flow material with handling similar to other more viscous flowables on the market.

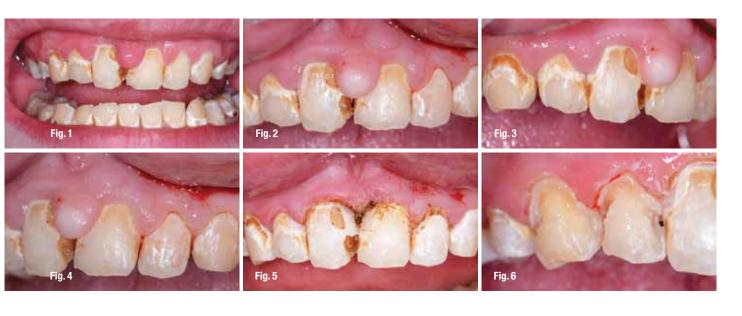

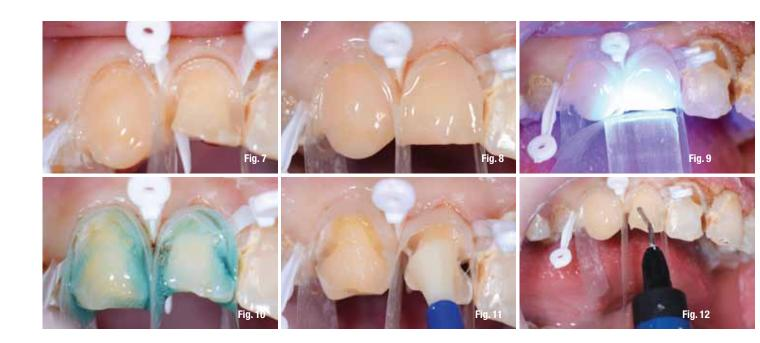

Will these flowable materials replace each of the more viscous composite materials? No. The sculptability and layering potential of conventional composites will always have a place in esthetic dentistry. Another advantage of a non-flowable material is void reduction in posterior composites as uncured flowable is followed by a more viscous material pushing out and displacing the flowable as the viscous compule material is injected.

_Patient exam and planning

A 15-year-old male came to the office with an "unpleasant" smile after having orthodontic treatment the previous year (Fig. 1). His primary concern was the hypertrophic tissue around his incisors and his cold and sweet sensitivity (Fig. 2). There was rampant decay, enlarged gingival tissue, poor hygiene and decalcification areas (Figs. 3, 4).

A full series of radiographs and photographic images were taken for treatment planning, marketing and case documentation. These images were studied, along with clinical exam notes, before treatment so that a basic plan was formulated. 14

A treatment plan was made to do 23 direct composite restorations over three appointments after a prophy, oral hygiene education and tray-delivered home topical fluoride delivery. The plan included laser gingivoplasty followed by restorations with Beautifil II because of its esthetics, ease of use, fluoride release and versatility.

After several weeks of maintained oral hygiene improvement, the surface of the anterior teeth would be re-contoured and enhanced at no additional charge.

_Soft-tissue enhancement

Lasers have become a critical component of smile rehabilitations, and if done with respect to periodontal tissues and biologic width, results can be a great enhancement to cosmetic treatment. ^{15,16} Diode lasers offer excellent control of tissue sculpting with very predictable healing and tissue tolerance as long as sound biologic principles are followed. ¹⁷⁻¹⁹ These principles must be understood during treatment in order to prevent possible chronic periodontal inflammation and unwanted gingival responses, such as redness, bleeding and irritation. ^{20,21}

On the first restorative appointment, a local anesthetic (Septocaine, Septodont, Lancaster, Pa.) was given and retractors (See More, Discus, Culver City, Calif.) were placed to keep the lips out of the way and to provide some isolation from saliva. An 810 mm diode laser (Odyssey, Ivolcar Vivadent, Amherst, N.Y.) was used on a relatively low wattage, 2.0, to sculpt the tissues and remove hyperplastic gingival tissue (Fig. 5).²²

Clean up and removal of the charred tissue was done with a microbrush and hydrogen peroxide. It is expected that the new soft-tissue location would be maintained or even improve with properly contoured restorations, good surface polish and continued plaque control.²³

_Giomer composite technique: maxillary

The goal of this one-hour restorative appointment was to provide improved esthetics and an environment to promote tissue recovery on the maxillary anterior. Tooth preparation was done with a 330

Fig. 7_Contour matrices were placed and a BAC containing 37 percent phosphoric acid etch was placed and rinsed.

Fig. 8_Several coats of a universal bonding agent were applied and air thinned.

Fig. 9_Beautifil Flow Plus was applied to cover all dentin and then cured.

Fig. 10_The contour matricies form a good gingival seal, keeping the crevicular fluids out while giving anatomical form to the material.

Fig. 11_The remaining cavities were restored with the same flowable material. Notice how the material holds its shape without running, even before curing.

Fig. 12_Light polymerization was done from facial, lingual and incisal to insure a high level of conversion.

(Images/Provided by Dr. Jack D. Griffin, Jr.)

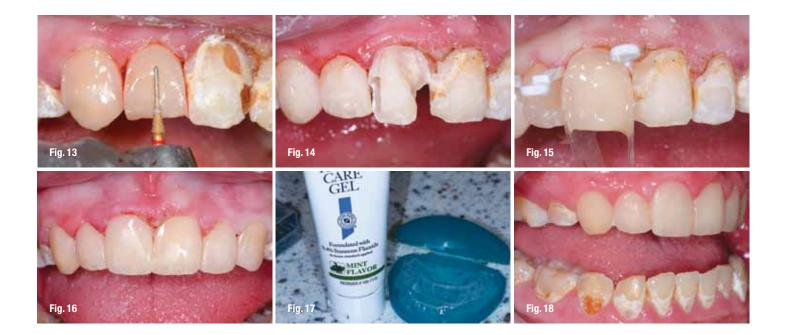

Fig. 13_Initial shaping was done with a finish diamond on high speed with water, making sure that the width and embrasures were adequate before restoring the adjacent teeth.

Fig. 14_Other teeth were prepared and restored in the same way.

Fig. 15_One-hundred percent of the restorations at this time were done with flowable material that has high fluoride release and re-chargeability.

Fig. 16_At the end of the first appointment, contouring was done but polishing was minimal because of time.

Fig. 17_Impressions were taken and bleach-type trays were given with topical fluoride. The goal was to keep the giomer material recharged for optimal healing.

Fig. 18_At the second appointment, two weeks after initial treatment, the gingiva showed marked improvement.

bur, finish diamond and a #2 slow-speed round bur (Fig. 6). Caries indicator (Sable Seek, Ultradent, South Jordan, Utah) was used to verify complete caries elimination and a long irregular bevel was placed on all enamel margins. Two teeth were done at a time.

A contoured anatomical matrix (Contour Matrix, Ivoclar Vivadent, Amherst, N.Y.) was placed and wedged loosely. The matrix extends slightly, providing a "sulcular seal" aiding in marginal integrity. These matrices not only increase restoration longevity, but also greatly increase placement efficiency.²⁴

The teeth were etched with 37 percent phosphoric acid (Etch 37, Bisco, Schaumburg, III.) for 10 seconds, rinsed thoroughly and left damp (Fig. 7). This etch contains benzalkonium chloride (BAC) for a continued antimicrobial effect. A universal bonding agent (All Bond Universal, Bisco, Schaumburg, III.) was applied in several layers, air thinned and cured (Fig. 8).²⁵

Beautifil Flow Plus, low flow, was placed into the preps, covering all dentin, and cured for 15 seconds (Fig. 10). The non-runny nature of this material and the great adaptability make this a great choice for dentin replacement. The remaining preparation was restored with the same material so that the entire restoration was done in this flowable nano-hybrid composite in a single shade of A2 (Fig. 11).²⁶

Curing was then done for 20 seconds from the facial, lingual and incisal to insure complete polymerization (Fig. 12). Initial contouring was done quickly with a finishing diamond (Diatech Direct, Charleston, S.C.) to provide basic anatomical shaping.²⁷

Tooth #8 was prepped, caries removed and restored in a similar fashion (Fig. 14). Because of the size and depth of this restoration, the flowable material was placed and cured in three different increments

(Fig. 15). The remaining anterior teeth were restored and shaped (Fig. 16). Minimal polishing was done at this time because of time constraints.

Alginate impressions were taken and flexible bleach-type trays were made. The high fluoride release and ability to be recharged make this giomer an ideal product in less than ideal oral environments such as this.²⁸

The potential of recurrent decay and the plaque formation that may compromise the gingival recontouring may be lessened by the sustained antimicrobial effect of this material.

The patient was given stannous fluoride at 0.4 percent with instructions to place it in the mouth overnight two to three times per week until all restorative work was completed. At that time, re-charging of the giomer material would continue between prophy appointments at once a week (Fig. 17).

_Second appointment: mandibular restorations

Two weeks later, a two-hour appointment was made to restore the mandibular teeth. The gingival health on the maxilla was consistent with better hygiene on restored teeth and bacterial control (Figs. 18, 19). The patient claimed to use the fluoride trays two to three times a week and was brushing at least once a day.

The patient's right side was done, first focusing on facial decay initially (Fig. 19). Cavity preparation, caries removal and enamel beveling as described above was completed with various burs. On the right bicuspid, a pinkish blush was noticed after decay removal with no obvious pulpal exposure (Fig. 20).

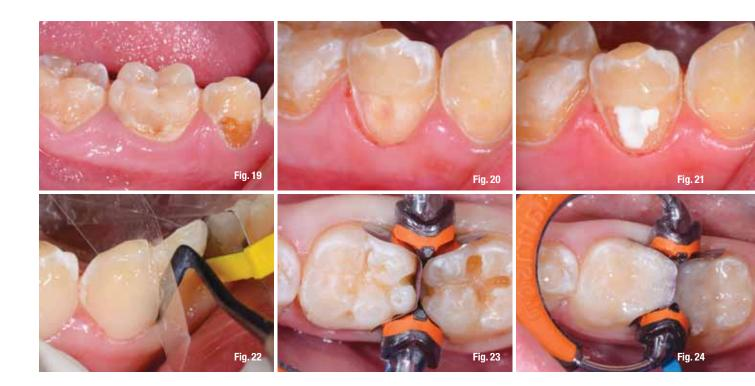

A bioactive liner (TheraCal, Bisco, Schaumburg, III.) was placed in a thin layer to stimulate secondary dentin formation and to seal deep pulpal dentin. This material was light cured and kept 2 mm away from restoration margins (Fig. 21). All facial lesions were restored using selective etching, a universal bonding agent and Beautifil Flow Plus as described above.

The matrices used varied. In the anterior, Mylar strips were used and held in place with a plastic instrument while the flowable material was light cured. Where a strip had trouble going through the contact, a FenderWedge (Garrison Dental, Spring Lake, Mich.) was used (Fig. 22). Shaping was done with a finish diamond and flame-shaped finish bur.

In the posterior, the teeth were isolated with a suction/light/bite-block system (Isolite, Santa Barbara, Calif.). Conservative preparations were done with a 330 bur and sectional matrices placed with a wedge and 3-D ring system (Garrison Dental, Spring Lake, Mich.) to insure tight, broad contacts (Fig. 23).

After etching and bonding, a 0.5 mm layer of the giomer flowable was placed on the pulpal floor and cured, creating a good polymerized layer protecting the pulp. A small amount of flowable was added again, left un-polymerized and the more viscous Beautifil II forced the flowable into all areas of voids leaving a dense fill (Fig. 24).

Shaping was done with a #6 round bur and a football-shaped finish bur, leaving excellent margins and contacts (Fig. 25). All restorations were completed on the right and then the Isolite unit was moved to the left side and restorations done in the same manner (Fig. 26).

_Final restorative appointment: maxillary enhancement

Three months after the initial flowable placement on the maxillary teeth, the patient returned still showing soft-tissue and hygiene improvement. This 1.5 hour appointment was completed to enhance the maxillary anterior teeth and complete several posterior maxillary restorations.

Using a finish diamond with water on a high-speed handpiece, the surfaces were roughened in an irregular way to provide depth to the re-surfacing (Fig. 27). All preparation was done about 3 mm away from the gingiva and the surface left wavy (Fig. 28). The materials used on the anterior were a universal bonding agent and etch, and both versions of the giomer material (Fig. 29).

The surfaces were etched with 37 percent phosphoric acid for 10 seconds, rinsed well and dried. This left a roughened, frosty appearance to the Beautifil Flow (Fig. 31).

The All Bond Universal has a high bond strength to polymerized composite without an air-inhibited layer and was applied in several coats and air thinned. (Fig. 32) Mylar strips were placed and the Beautifil Flow Plus low flow was placed in the center of the tooth and left uncured.

This material helps to wet the surface and decrease void as the more viscous material was applied directly over it. A1 Beautifil from a compule was applied to each tooth, sculpted and cured using a free-handed technique.²⁹ Most of the less viscous flowable was wiped away with the plastic instrument. The

Fig. 19_The lower quadrants were done at this appointment, starting with the right side. Facials were done first, followed by interproximal to reduce the chance of bleeding.

Fig. 20_After complete caries removal, pink blush was noticed.

Fig. 21_Before bonding, a hydroxyapatite promoting liner was placed to stimulate dentin bridge formation.

Fig. 22_Various matrices were used, including Mylar strips and a wedge-sectional combination called a FenderWedge where contacts were very tight.

Fig. 23_Isolation in the posterior was done with an Isolite and the teeth were prepped. Sectional matrices were placed along with a 3-D ring.

Fig. 24_Etching, rinsing and flowable liner were completed followed by Beautifil II from a compule.

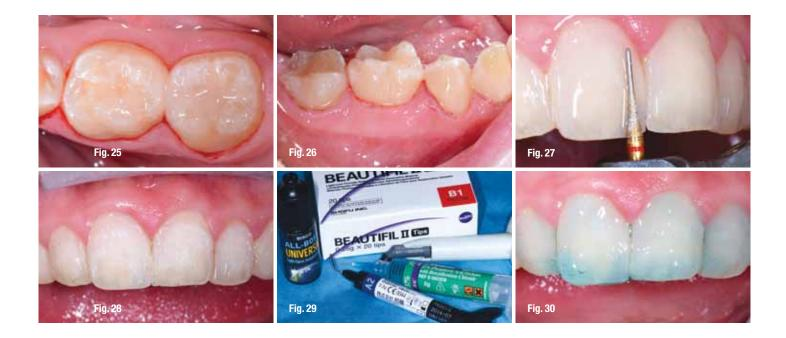

Fig. 25_The restorations show excellent margins with broad, deep, tight contacts.

Fig. 26_Shaping was completed with a finish diamond, finish bur and

Fig. 27_At the third and final restorative appointment, the maxillary anteriors were enhanced.

A finish diamond was used with water to roughen the surface of the Beautifil Flow Plus from the first appointment.

Fig. 28_The surface was irregular and kept 3 mm from the gingiva.

Fig. 29_The materials used during this enhancement included 37 percent etch, a universal bonding agent, flowable and more viscous composite.

Fig. 30_The teeth were isolated with retractors, etched for 10 seconds and rinsed thoroughly.

lighter surface shade brightens the smile while giving vitality to the restorations that were placed over the darker A2 shade from the first restorative appointment. Initial contouring was done with a finish diamond on high speed with water.^{30–32}

Shaping and polishing was completed with a flexible disk system (Super Snap Rainbow, Shofu, San Marcos, Calif.). This system features a sequence of very thin, flexible disks that are very efficient at shaping embrasures, final shaping and high polish without metal in the center that may gouge or scratch the restoration surface (Fig. 34). The giomer material is easily polished and rivals many nano-hybrids on the market today.³³

_Results

Obviously, a great improvement was realized for a boy who said he "never smiled until now" (Fig. 37). It would be naïve to think that these restorations will last him his entire life without the need for more definitive porcelain restorations or other cosmetic procedure. However, the improvement in self-esteem, the decrease in sensitivity and the feeling of better oral health may help to stimulate him to be committed to better oral care. After six months, the improvement in soft- and hard-tissue health is undeniable (Fig. 38). The attached tissue stippling and lack of bleeding clearly shows how well the soft tissues tolerate these materials.

The giomer materials have excellent esthetics and strength, which combined with the high long-term fluoride release make these materials a strong consideration in most all direct restorative cases. The patient has continued fluoride treatments at home

on average about every one to two weeks, as often as he can remember. Now, if we can just keep him from losing his trays for the third time._

_References

- 1. Vargas M. Conservative aesthetic enhancement of the anterior dentition using a predictable direct resin protocol. Prac Proced Aesthet Dent.2006;18(8):501–507.
- Fahl, N. The direct/indirect composite resin veneers: a case report. Pract Periodont Aesthet Dent. 1996;8(7):627–638.
- Milnar F. A minimal intervention approach to the treatment of a class IV fratcture. J of Cosmet Dent 21(4):106–112;2006.
- 4. Christensen GJ. Bonding to dentin and enamel where does it stand in 2005? J Am Dent Assoc. 136(9):1299–1302;2005
- Terry DA. Direct composite resin restoration of adolescent class IV tooth fracture: a case report. Prac Perio Aesthet Dent. 12(1):23–29;2000.
- Wiegand A, Buchalla W, Attin T. Review on fluoride-releasing restorative materials—fluoride release and uptake characteristics, antibacterial activity and influence on caries formation. Dent Mater. 2007 Mar;23(3):343–362. Epub 2006 Apr 17.
- Ikemura K, Tay FR, Endo T, Pashley DH. A review of chemical-approach and ultramorphological studies on the development of fluoride-releasing dental adhesives comprising new prereacted glass ionomer (PRG) fillers. Dent Mater J. 2008 May;27(3):315–339.
- Itota T, Carrick TE, Yoshiyama M, McCabe JF.

American Academy of Implant Prosthodontics Linkow Implant Institute





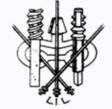



AIC Basic Dental Implant Training

COURSE OBJECTIVES

Upon completion of this 5-day comprehensive implant education program, the clinician will be able to accomplish the following:

- Identify cases suitable for dental implants.
- Diagnose and establish a treatment plan for preservation and restoration of edentulous and partially edentulous arches.
- 3. Demonstrate competency in placement of single tooth implants, soft tissue management and bone augmentation.
- Obtain an ideal implant occlusion.
- 5. Work as a part of an implant team with other professionals.
- Incorporate implant treatments into private practice with quality results, cost effectiveness and profitability.

Call Today to Register! Tel. 201-944-2788

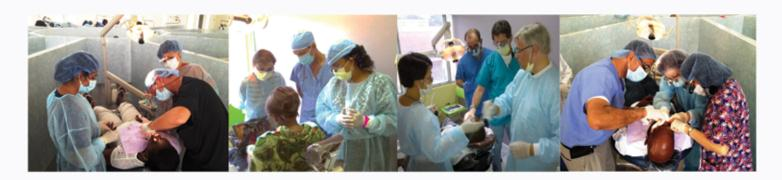

A hands-on learning opportunity to place 2-6 implants on actual patients, in a dental school setting

COURSE DESCRIPTION

During this 5-day course, clinicians will learn how to perform preservation-oriented implant procedures with confidence and competency. Participants will also learn how to make extensive treatments more cost effective, while adhering to currently accepted concepts of implant therapy. The course includes one and one-half days of lectures, one-half day of hands-on workshops on anatomic models and three days of implant placements on provided patients. One-on-one instruction by course faculty is provided with procedures and techniques that can be immediately implemented into office situations.

Westbury, New York, November 29, December 5, 6, 12, 13, 2012.

Doctors will participate in at least 2 live surgeries. Tuition: \$4,000. Credits: 35 C.E.

Fort Lee, New Jersey, December 14, 15, 2012, January 4, 5,12, 2013.

Doctors will participate in at least 2 live surgeries. Tuition: \$4,000. Credits: 35 C.E.

Kingston, Jamaica, January 13-17, September 26-30, 2013. An increadible hands-on learning opportunity to place 2-6 implants on actual patients in a dental school setting!

Every participant will insert 2-6 implants under supervision. 35 C.E. credits. Tuition of \$8,700 includes 5-day course, hotel (7 nights), breakfasts, lunches and island transfers.

Call Today to Register! Tel. 551-655-1909 www.ADIseminars.com



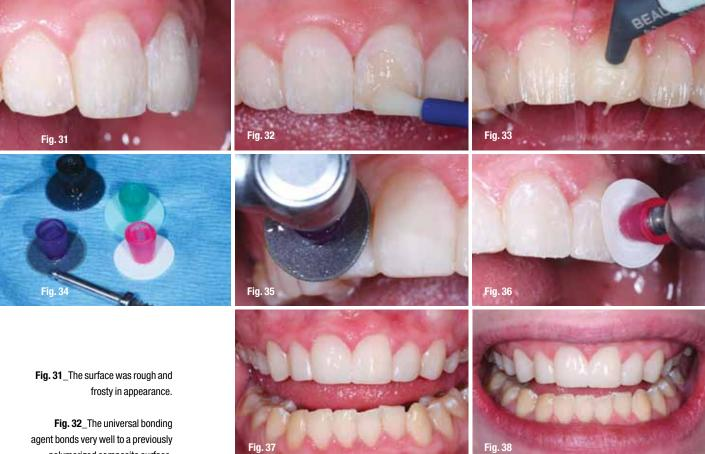

polymerized composite surface, is clear and has a very low film thickness.

Fig. 33_Mylar strips were placed and the A1 Beautifil II was injected onto uncured flowable on each tooth. Sculpting was done with a plastic instrument and cured.

Fig. 34 Initial contouring was done with a finish diamond, which was followed by Super Snap disks.

Fig. 35_The black disk was used with light pressure to improve form. The embrasures were primarily formed with the purple disk.

Fig. 36_The green and red disks complete the polish.

Fig. 37_Excellent hard- and soft-tissue result with a great improvement in oral health.

Fig. 38_The smile is much improved as the patient continues at home fluoride use and brushing.

Fluoride release and recharge in giomer, compomer and resin composite. Dent Mater. 2004 Nov;20(9):789-795.

- Gordan W, Mondragon E, Watson RE, Garvan C, Mjör IA. A clinical evaluation of a self-etching primer and a giomer restorative material: results at eight years. J Am Dent Assoc. 2007 May;138(5):621-627.
- 10. Valeria V. Gordan, DDS, MS; Eduardo Mondragon; Ronald E. Watson, DDS, MAE; Cyndi Garvan, PhD; Ivar A.Mjör, BDS, MSD, MS, Dr.odont. JADA, Vol. 138, May 2007.
- 11. Jyothi K, Annapurna S, Kumar AS, Venugopal P, Jayashankara C. Clinical evaluation of giomerand resin-modified glass ionomer cement in class V noncarious cervical lesions: An in vivo study. J Conserv Dent. 2011 Oct;14(4):409-413.
- 12. Company data, www.shofu.com.
- 13. Beautifil Flow Plus. Inside Dentistry. Tech profile; February, 2011(108).
- 14. Griffin JD Jr. Assessing aesthetic composite veneer placement via digital photography. Pract Proced Aesthet Dent. 19(5):2889-2894;2007.
- 15. Adams TC, Pang PK. Lasers in aesthetic dentistry. Dent Clin North Am. 2004;48(4):833-860.
- 16. RiceJH.Laseruseinfixed, removable, and implant

- dentistry. Dent Clin North Am. 2000;44(4):767-777.
- 17. Coluzzi DJ. Fundamentals of dental lasers: science and instruments. Dent Clin North Am. 2004:48:751-770.
- 18. Kokich VG, et al. Gigival contour and clinical crown length: their effect on the esthetic appearance of maxillary anterior teeth. Amer J Orthod. 1994;86(2):89-94.
- 19. Yeh S, Andreana S. Crown lengthening: basic principles, indications, techniques and clinical case reports. NY State Dental J. 2004;70(8):30-36.
- 20. Padbury A Jr, Eber R, Wang HL. Interactions between the gingival and the margin of restorations. J Clin Peridontol. 2003;30(5):379-385.
- 21. Nemcovsky CE, Artzi Z, Moses O. Preprosthetic clinical crown lengthening procedures in the anterior maxilla. Prac Proced Aesthetic Dent. 2001;13(7):581-588.
- 22. Press J. Effective use of the 810 nm diode laser within the wellness model. Prac Proced Asthet Dent, 2006. Oct; 18(9): suppl, 18–21.
- 23. Cunliffe J, Grey N. Crown lengthening surgery-indications and techniques. Dent Update. 2008;35(1):29-35.

- 24. Belvedere, PC. Direct bulk placement for posterior composites using an anatomically shaped clear matris creating true anatomic interproximal surfaces. J Indiana Dent Assoc. 2006;85(1):14–18.
- 25. Vargas M. Conservative aesthetic enhancement of the anterior dentition using a predictable direct resin protocol. Prac Proced Aesthet Dent.2006;18(8):501–507.
- 26. Chyz G. Postorthodontic restoration of worn incisal edges. Contemp Esthet. 10(4):36–39;2006
- 27. Rosenthal L. The art of tooth shaping and recontouring. Dent Today. 16(4):1997.
- 28. Dhull KS, Nandlal B. Effect of low-concentration daily topical fluoride application on fluoride release of giomer and compomer: an in vitro study. J Indian Soc Pedod Prev Dent. 2011 Jan–Mar;29(1):39–45.
- 29. Dietschi D. Free-hand composite resin restorations: a key to anterior aesthetics. Pract Periodontics Aesthet Dent. 7(7):15–25;1995.
- 30. Jackson RD. Understanding the characteristics of naturally shaded composite resins. Pract Proced Aesthet Dent. 15(8):577–585;2003. Christensen GJ. Bonding to dentin and enamel

- where does it stand in 2005? J Am Dent Assoc. 136(9):1299–1302;2005
- 31. Terry DA. Direct composite resin restoration of adolescent class IV tooth fracture: a case report. Prac Perio Aesthet Dent. 12(1):23–29;2000.
- 32. Fahl, N. The direct/indirect composite resin veneers: a case report. Pract Periodont Aesthet Dent. 1996;8(7):627–638.

about the author

cosmetic



Jack D. Griffin Jr., DMD, MAGD, has a practice in St. Louis county, Miss., where he and his staff have maintained a 50 to 55 percent overhead for 20 years while doing all phases of general dentistry, from highend cosmetic procedures to everyday restorative and preventive care. Griffin, who has a passion for sharing what he has learned, was awarded diplomat status with the American Board of Aesthetic Dentistry (ABAD), accreditation with the American Academy of Cosmetic Dentistry (AACD) and mastership in the Academy of General Dentistry (AGD). He has published many articles in professional journals and lectured for a variety of dental groups. You may reach him at esmilecenter@aol.com or online at www.eurekasmile.com.

ΑD

